Original Article

• Received: March 24, 2016 • Revised: April 26, 2016 • Accepted: April 29, 2016 • Published Online: May 2, 2016

ABSTRACT

Chinedu Adive Akwuobu, Kennedy Foinkfu Chah, Stephen Ike Oboegbulem and Jude S. Rabo

arginini in experimental West African Dwarf goats

AFFILIATIONS

Chinedu Adive Akwuobu

• Jude S. Rabo

Department of Veterinary Pathology and Microbiology, Federal University of Agriculture, PMB 2373, Makurdi, Nigeria.

• Kennedy Foinkfu Chah Department of Veterinary Pathology and Microbiology, University of Nigeria,

Nsukka, Nigeria. • Stephen Ike Oboegbulem Department of Veterinary Public Health and Preventive Medicine, University of

Nigeria, Nsukka, Nigeria.

CORRESPONDENCE

Chinedu Adive Akwuobu

Department of Veterinary Pathology and Microbiology, Federal University of Agriculture, PMB 2373, Makurdi, Nigeria. E-mail: akwuobu.chinedu@uam.edu.ng

Objective: This study was carried out to assess the pathogenicity of local isolates of *Mycoplasma ovipneumoniae* and *M. arginini* in West African dwarf goats (kids) in

Pathogenicity of local isolates of Mycoplasma ovipneumoniae and Mycoplasma

Nigeria. Materials and methods: A total of 22 goats aged less than 1-year were purchased from markets. The goats were divided into six groups comprising of four experimental groups (EG; 4 in each) and two control groups (CG; 3 in each). The goats were fed ad libitum with standard diets and safe water. Groups EG1 and EG2 were infected with M. ovipneumoniae through trans-tracheal (TT) and intravenous (IV) routes, respectively, while those in groups EG3 and EG4 were infected with M. arginini through the same routes. Goats in groups CG1 and CG2 were inoculated with sterile Mycoplasma broth through TT and IV routes, respectively. In all cases, the amount of bacteria inoculated was 1.5x10⁸ cells/mL. After the onset of the disease in goats, re-isolation of Mycoplasma was performed by culturing on mycoplasma agar supplemented with mycoplasma supplement G. The goats were monitored for 14 days post-infection (PI) to observe respiratory signs and mortality. Post-mortem (PM) examination was performed on each animal that died, while one surviving goat from each of the groups was sacrificed at 14 days PI for PM. After PM, histopathology was performed to observe the changes in tissues.

Results: Cough and nasal discharges were observed in all the experimentally infected goats seven days PI. Mortalities were recorded in goats in EG1 (two goats), EG2 (one goats), EG3 (two goats) and EG4 (one goat). At PM, pneumonic lesions were observed in the lungs of all the experimentally infected goats.

Conclusion: This study provides evidence that the local isolates of *M. ovipneumoniae* and *M. arginini* strains are pathogenic for goats in Nigeria.

KEYWORDS

Bronchopneumonia, Emphysema, Goat, Mycoplasma, Pathogenicity, Pneumonia

How to cite: Akwuobu CA, Chah KF, Oboegbulem SI, Rabo JS (2016). Pathogenicity of local isolates of *Mycoplasma ovipneumoniae* and *Mycoplasma arginini* strains in experimental West African Dwarf goats. Journal of Advanced Veterinary and Animal Research, 3(3): 242-251.

http://bdvets.org/javar/

Akwuobu et al./ J. Adv. Vet. Anim. Res., 3(3): 242-251, September 2016 242



September 2016 Vol 3 No 3, Pages 242-251.

INTRODUCTION

Many species of *Mycoplasma* are involved in the pathogenesis of pneumonic syndromes in small ruminants (Bölske et el., 1994; March et al., 2000; Madanat et al., 2001; Thomas et al., 2002; Wesonga et al., 2004; OIE, 2008; Awan et al., 2009). Mycoplasma mycoides subspecies mycoides (large colony type), *M. mycoides* subspecies capri, *M. arginini, M. ovipneumoniae, M. agalactiae* and *M. capricolum* are the commonly involved species for the mycoplasmal infections in small ruminants.

Mycoplasma species also cause other disease syndromes such as polyarthritis and mastitis (Kinde et al., 1994; Kusiluka and Kambarage, 1996; Quinn and Markey, 2003; Nicholas, 2005) and contagious agalactia, which is characterised by arthritis, keratoconjunctivitis, pneumonia, and in females, mastitis and occasional abortion (Madanat et al., 2001; Peyraud et al., 2003; Verbisck-Bucker et al., 2008). However, *M. agalactiae* is the classical aetiological agent of the disease (Nicholas, 2005).

Despite reports incriminating M. ovipneumoniae (Goltz et al., 1986; Black et al., 1988; McAuliffe et al., 2005; Sharif and Muhammad, 2009; Azizi et al., 2011) and M. arginini (DaMassa et al., 1992) in diseases of small ruminants, many researchers (Thiaucourt and Bolske, 1996; Martrenchar et al., 1995) believe that these mycoplasmas are saprophytes (non-pathogenic). These mycoplasmas are reported in the pathogenesis of pneumonic syndromes in small ruminants in different parts of the world (OIE, 2008). M. ovipneumoniae, as reported by Nicholas et al. (2008), can predispose animals to pasteurellosis and viral infections and it has been reported by Azizi et al. (2011) as an important agent of respiratory disease in sheep. According to the reports of Ayling and Nicholas (2007), M. ovipneumoniae causes atypical pneumonia and is frequently isolated from the lung, trachea and nose and occasionally from the eyes of sheep with pneumonia but can also be found in the respiratory tract of healthy sheep (DaMassa et al., 1992). Reports show growing evidence incriminating these agents in goat disease. Egwu et al. (2012) isolated M. ovipneumoniae from normal and pneumonic lungs of small ruminants in Maiduguri municipal abattoir, Borno State, Northeast Nigeria. Akwuobu et al. (2014) also isolated M. ovipneumoniae and M. arginini from the nasal cavity of small ruminants with and without nasal discharges in Benue State, Northcentral Nigeria. DaMassa et al. (1992) reported isolation of M. arginini from cases of ovine keratoconjunctivitis, pneumonic sheep lungs, mouth, and oesophagus by other researchers. In contract, in an experimental trial by Jones (1985), M. arginini was not mastitogenic when injected into the lactating mammary gland of goats, but it

persisted in sheep udders at high titer for at least 9 days, causing lacteal neutrophilia without alteration in milk consistency and/or appearance (DaMassa et al., 1992). Goltz et al. (1986) also observed pathological lesions in the respiratory tract of goats inoculated with *M. arginini* in their study but did not attribute the lesions to *M. arginini*.

In spite of these reports of clinical cases involving *M. ovipneumoniae* and *M. arginini* in small ruminants, many researchers still consider these mycoplasmas as nonpathogenic organisms. Despite reports on the prevalence of these mycoplasmas, *M. ovipneumoniae* in particular, in northern parts of Nigeria, there is no information on the pathogenicity of the strains of these organisms in small ruminant in Nigeria. This investigation was carried out to determine, for the first time, the experimental pathogenicity of the strains of *M. ovipneumoniae* and *M. arginini* for West African Dwarf goats (kids) in Benue State, North-central Nigeria.

MATERIAL AND METHODS

Ethical approval: The experiment was performed with approval of the Animal Ethics Committee of the College of Veterinary Medicine, Federal University of Agriculture, Makurdi.

Experimental animals: Twenty-two (22) apparently healthy West African Dwarf goats (less than 1-year), obtained from goat markets within Makurdi, were used for the experiment. On arrival, the goats were housed in the large animal unit of the Veterinary farm, Federal University of Agriculture, Makurdi. The large animal unit was cleaned and disinfected before the arrival of the goats. The goats were vaccinated against peste des petits ruminants (PPR) 2 days after arrival. They were then assigned into six groups of four goats per group namely: groups EG1, EG2, EG3 and EG4, and three goats in groups CG1 and CG2. The groups were kept in separate compartments and were fed daily with cut grass. Drinking water was provided ad libitum. The goats were healthy and Mycoplasma organisms were not isolated from their nasal cavities for a period of 10 days prior to the experimental infection.

Inocula: Local isolates of *Mycoplasma* species from small ruminants (sheep and goats) were obtained from the Department of Veterinary Pathology and Microbiology, Federal University of Agriculture, Makurdi, Nigeria. These isolates were previously identified in the Veterinary Laboratory Agency (VLA), Weybridge, Woodham Lane, New Ham, Addlestone, Surrey, KT15 3NB using molecular methods according to Muyzer et al. (1993) with minor modifications described by <u>McAuliffe et al. (2005)</u>. Extraction of DNA, 16S rDNA PCR and denaturing gradient gel electrophoresis (DGGE) were employed in the confirmation and speciation of the *Mycoplasma* isolates. Strains of *M. ovipneumoniae* and *M. arginini* were used as challenge organisms for the pathogenicity assay. The selected strains were isolated from small ruminants with nasal discharges. These strains were cultured five times in mycoplasma broth before used for the study. The preparation of the inoculum for each goat was done by obtaining a standardized suspension of whole cell broth culture (1.5x10⁸ cells/mL) of each test *Mycoplasma* strain using spectrophotometer at OD₆₀₀. Aliquots of the broth cultures were streaked on mycoplasma agar to ascertain that the challenge suspensions were not contaminated.

Infection of experimental animals: The experimental infection procedure was performed according to Wesonga et al. (2004) with minor modifications. All goats in groups EG1 and EG2 were inoculated with the prepared suspension $(1.5 \times 10^8 \text{ cells/mL})$ of M. ovipneumoniae while goats in groups EG3 and EG4 were inoculated with M. arginini. Those in control groups CG1 and CG2 were inoculated with sterile mycoplasma broths. Following proper restraining, goats in groups EG1 and EG3 were respectively inoculated trans-tracheally with 1 mL suspensions of M. ovipneumoniae and M. arginini. One mL Tuberculin syringe (Jiangsu Jichun Medical Devices Co., Ltd, Zhenglu Industrial Park, Wujin, Changzhou, China) was used to deposit the inocula into the trachea after shaving and disinfection (with 75% ethanol) of a small area in the ventral region of the neck of the experimental goats. Goats in groups EG2 and EG4 were inoculated intravenously via the right jugular vein with 2 mL suspensions of M. ovipneumoniae and M. arginini respecttively. Goats in CG1 received 1 mL of sterile mycoplasma broth (Oxoid®, CM0403B; Wade Road Basingstoke, Hampshire, RG24 8PW, UK) transtracheally while goats in CG2 were injected with 2 mL of sterile mycoplasma broth intravenously.

Sample collection: The body temperature and clinical signs attributable to pneumonia were recorded. Nasal swabs were collected as soon as respiratory signs were observed in the goats, for mycoplasmal isolation. From each group, one surviving kid was humanely sacrificed two weeks post-infection (PI) for post-mortem examination with a detailed examination on the respiratory tract. Kids that died earlier also underwent post-mortem examina-tion. Samples of the trachea and the lungs were also collected for mycoplasmal isolation and for histological examination.

Isolation of *Mycoplasma*: Nasal swabs and lung tissues collected from the experimentally infected animals were cultured for *Mycoplasma* organisms by inoculation onto mycoplasma agar base (Oxoid[®], CM0401B; Wade Road Basingstoke, Hampshire, RG24 8PW, UK) supplemented with mycoplasma supplement G (Oxoid[®], SR0059C; Wade Road Basingstoke, Hampshire, RG24 8PW, UK).

Histopathology: Trachea and lung tissues for histopathological examination were processed using standard operating procedure for manual tissue process-ing as described by Drury and Wallington (1980). The slides were viewed under light microscopy and their photographs were taken.

RESULTS

All the goats were healthy and were eating well at the time of inoculation and those that were given transtracheal inoculation coughed for a few seconds after administration of the inocula. Mild fever was observed in goats in group EG1 four days PI. The fever persisted for 7 days. None of the goats in the other groups developed high body temperature throughout the experimental period. Rectal temperature variations of less than 1°C were recorded in all the goats in all groups except one in group EG3 with rectal temperature variation of 2.7°C below the initial rectal temperature (Table 1). Mean rectal temperature values of the goats within and between the were not statistically groups different (P > 0.05)throughout the experimental period (Table 1).

After day 3 post-inoculation, all the goats in group EG1 were found to have mucoid nasal discharges. Goats in this group were depressed and inactive on day 7 post-inoculation (**Figure 1, Panel A**). Between days 5 and 7 post-inoculation, the goats in groups EG2, EG3 and EG4 were seen to have nasal discharges. Also the goats in groups EG1, EG3 and EG4 were found to have ocular discharges (slight conjunctivitis) 7 days PI (**Figure 1, Panel B**).

Mortality was recorded in all the experimentally infected groups (**Table 2**). Six goats were died within 10 days of the experimental infection. By day 10 PI, two of the goats infected trans-tracheally and one of the goats infected intravenously with *M. oripneumoniae* died. Similarly, two of the goats infected trans-tracheally and one of the goats infected intravenously with *M. arginini* died by day 10 PI. No mortality was recorded in the control groups.

No apparent gross lesions were observed in the lungs of goats in the control groups. Post-mortem examination

Experimental groups/	Animal no.	Rectal temperature (°C)								
Inoculum		PrI	4 days PoI	7 days PoI	10 days PoI	IMRT				
EG1 (TT):	2	37.5	37.7	38.2	37.4	37.7				
M. ovipneumoniae	7	39.3	40.0	40.2	37.8	39.3				
-	3	38.4	38.0	39.2	-	38.5				
	10	37.2	37.9	-	-	37.6				
	GMRT±SD	38.1±0.9	38.4±1.1	39.2±1.0	37.6±0.3					
EG2 (IV):	15	37.5	37.2	37.9	36.7	37.3				
M. ovipneumoniae	14	39.3	38.2	38.5	-	38.7				
-	17	38.2	37.8	38.5	37.6	38.0				
	6	38.6	38.2	39.6	38.5	38.7				
	GMRT±SD	38.4±0.8	37.9±0.5	38.6±0.7	37.6±0.9					
EG3 (TT):	18	39.0	39.0	38.8	39.0	39.0				
M. arginini	4	38.1	37.2	37.3	37.1	37.4				
_	20	38.6	35.9	-	-	37.3				
	6	38.4	-	-	-	30.4				
	GMRT±SD	38.5±0.4	37.4±1.6	38.1±1.1	38.1±1.3					
EG4 (IV):	24	38.2	38.8	38.8	38.3	38.5				
M. arginini	22	37.7	38.2	-	-	38.0				
	25	38.1	38.0	38.5	38.8	38.4				
	21	39.2	39.5	39.9	39.9	39.6				
	GMRT±SD	38.3±0.6	38.6±0.8	39.1±0.7	39.0±0.8					
CG1 (TT):	5	38.1	38.2	38.1	38.0	38.1				
Sterile broth	19	37.5	38.3	38.6	38.5	38.2				
	13	38.5	38.6	38.5	38.7	38.6				
	GMRT±SD	38.0±0.5	38.4±0.2	38.4±0.3	38.4±0.1					
CG2 (IV):	23	38.2	38.4	38.8	38.3	38.4				
Sterile broth	12	40.0	39.4	40.2	38.8	39.6				
	26	39.3	38.3	39.4	37.7	38.7				
	GMRT±SD	39.2±0.8	38.7 ± 0.9	39.5±0.6	38.3±0.8					

PrI = Pre-Infection; PoI = Post-Infection; GMRT = group mean rectal temperature; IMRT = individual mean rectal temperature.

	C 3 C . 1	· · · · · · · · · · · · · · · · · · ·	AC' D (• /1	• • •
Lable ' Uathogony att	of Marchlasma cooc	Noc in Wort	Atmoore Dirigent	monto (Ir	
Table 2: Pathogenicity	OI / VI V(U) U(U) U(U) V(U) SDEU	JES III WEST	A = A = A = A = A = A = A = A = A = A =	YUAIS IK	10.51
	011111000000000000000000000000000000000	100 111 11 000	i iiiiouii io wuii	Source (II	incirc)

Inoculum	Groups	Mortality of kids at days post-infection												
		1	2	3	4	5	6	7	8	9	10	11	12	Total
M. ovipneumoniae	EG1 (TT)	0/4	0/4	0/4	0/4	1/4	0/4	0/4	0/4	0/4	1/4	0/4	0/4	2/4
	EG2 (IV)	0/4	0/4	0/4	0/4	0/4	0/4	0/4	1/4	0/4	0/4	0/4	0/4	1/4
M. arginini	EG3 (TT)	0/4	0/4	0/4	1/4	0/4	1/4	0/4	0/4	0/4	0/4	0/4	0/4	2/4
_	EG4 (IV)	0/4	0/4	0/4	0/4	1/4	0/4	0/4	0/4	0/4	0/4	0/4	0/4	1/4
Sterile broth	CG1 (TT)	0/3	0/3	0/3	0/3	0/3	0/3	0/3	0/3	0/3	0/3	0/3	0/3	0/3
	CG2 (IV)	0/3	0/3	0/3	0/3	0/3	0/3	0/3	0/3	0/3	0/3	0/3	0/3	0/3

* = Number dead/Number infected

revealed pneumonic lesions in the lungs of all the experimentally infected goats (Figure 2, Panels A-D). The lesions ranged from mild to severe congestion and edema. The two goats necropsised in group EG1 showed severe gross lung lesions. The entire lungs of goat no. 3 that died 10 days PI in this group were severely congested with mild edema (Figure 2, Panel A). Slight adhesion of the pleural surface to the wall of the thoracic cavity was observed in goat no. 7 that was sacrificed in the same group (Figure 2, Panel B). The lungs revealed mild edema and severe congestion of the cranial and medial

lobes of the lungs and diffuse nodules in the caudal lobes of the lungs. In group EG2, the entire lungs of the goat no.14 that died 8 days PI were severely congested while the lungs of the sacrificed goats (n=15) were edematous, congested and showed diffuse marbling (**Figure 2, Panel C**). The lungs of goats (n=20) that died 6 days PI and that of the sacrificed goats (n=4) (**Figure 2, Panel D**) in group EG3 showed mild edema and congestion. Lungs of goat no. 22 that died 5 days PI were edematous and congested while the sacrificed goat (n=21) in group EG4 had mildly congested lungs.



Figure 1: Kids experimentally infected with local isolates of *Mycoplasma* species (Panels A and B). A) Infected with *M. ovipneumoniae*, inactive and depressed 7 days post-infection. B) Ocular discharges (arrow) in a kid experimentally infected with *M. arginini* 7 days post-infection.

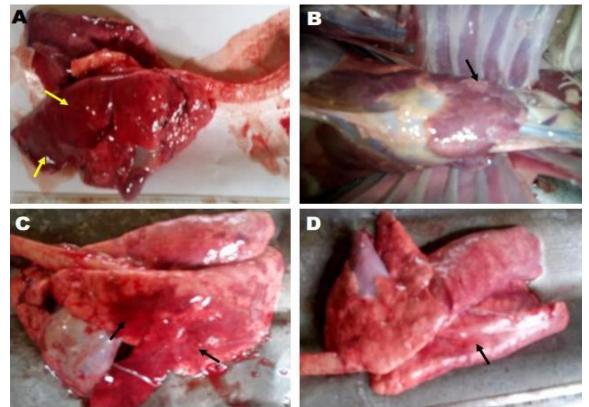

Figure 2: Gross lesions in lungs of kids experimentally infected with the local isolates of *Mycoplasma* species (Panels A, B, C, and D). A) Severe congestion (arrows) in lungs of kid experimentally infected with *M. ovipneumoniae*, 10 days post-infection (PI). B) Adhesion of pleural surface to the thoracic wall (arrow) in kid experimentally infected with *M. ovipneumoniae*, 12 days PI. C) Congestion and edema (arrows) in lungs of kid infected with *M. arginini*, 12 days PI. D) Mild edema and congestion in lungs of kid infected with *M. arginini*, 12 days PI.

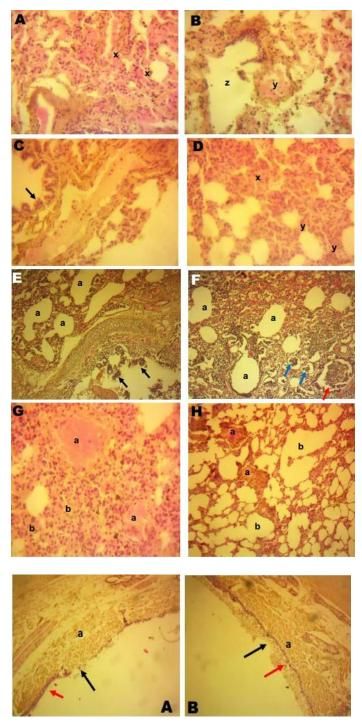

Figure 3: Histological lesions in lungs of kids experimentally infected with the local isolates of Mycoplasma species (Panels A-H). Group EG1: Interstitial pneumonia involving edema with infiltration of leukocytes in the lungs of infected goat with M. ovipneumoniae (Panels A, B and D). A and D- alveoli containing edema fluid with infiltration of leukocytes (x). B- extended alveolus (z) with lymphocyte infiltration and alveolus (y) containing edema fluid and few leukocytes. C) Bronchopneumonia involving edema and thickening of the bronchial epithelium (arrow) due to infiltration of neutrophuls. D) thickening of intraalveolar septa due to infiltration of neutrophiles (y). (H&E 400x). Group EG2: Lungs of experimentally infected goat with M. ovipneumoniae (Panels E and F). E) emphysema (a), bronchopneumonia involving infiltration of the bronchial epithelium with neutrophils (b) and necrosis of the epithelial cells of the bronchus (black arrow). (H&E 40x). F) infiltration of alveoli (blue arrow) and bronchiole (red arrow) with neutrophils. (H&E 100x). G) EG3: Acute interstitial pneumonia in the lungs of goat infected with M. arginini. Note: hyperaemia of pulmonary capillaries (a), severe infiltration of leukocytes in the interstitial tissues and alveoli (b). (H&E 400x). : H) Group EG4: Lungs of experimentally infected goat with M. arginini. Note: mild pneumonitis involving Congestion (a) and distended alveoli (b) with mild infiltration of the interstitial tissues with leukocytes. (H&E 100x).

Figure 4: Trachea of goat experimentally infected with local isolates of *Mycoplasma* species (Panels A and B). Note: tracheitis with leukocyte infiltration (red arrow), disruption of the columnar epithelium of the trachea (black arrow), and edema of lamina propria (a). (H&E 100x).

Histologic lesions observed in the lungs of the experimentally infected goats ranged from mild to severe bronchitis and bronchiolitis involving mild to severe edema, congestion, emphysema and infiltration of lung tissues with leukocytes (Figure 3, Panels A-H). No histologic lesions were observed in the control groups. The histopathological changes observed in the lungs of goats in group EG1 were characterized by mild interstitial pneumonia occurring in foci and mild edema and

congestion with focal infiltration of leukocytes (Figure 3, **Panels A, B**). Alveoli containing edema fluid with infiltration of leukocytes and areas of emphysema were observed. Thickening of bronchial epithelium, which was heavily infiltrated with neutrophils, and mild infiltration of bronchiole and lamina propria with neutrophils and mononuclear inflammatory cells were also observed in this group (Figure 3, Panels C, D).

In group EG2, the lesions comprised of bronchopneumonia, bronchiolitis and emphysema. The bronchial epithelium, bronchiole and alveoli were infiltrated with neutrophils with necrosis of the epithelial cells of the bronchus (**Figure 3, Panels E, F**).

The histologic lung lesions observed in goats in group EG3 included acute interstitial pneumonia, hyperaemia of pulmonary capillaries, edema, congestion, emphysema and severe infiltration of leukocytes in the interstitial tissues and alveoli (**Figure 3, Panel G**).

In group EG4, the histologic lung lesions observed in the goats were mild pneumonitis involving congestion, distended alveoli and mild infiltration of the interstitial tissues with leukocytes (**Figure 3, Panel H**).

The histologic lesions observed in the trachea of the experimentally infected goats comprised of mild and severe tracheitis. The lesions were characterized by infiltration with leukocytes and disruption of the pseudostratified ciliated columnar epithelium, necrosis and edema of the lamina propria of the trachea (**Figure 4, Panels A, B**).

DISCUSSION

The pathogenicity assay, using goats (kids), showed that the strains of *M. ovipneumoniae* and *M. arginini* tested were pathogenic. Clinical signs and mild to severe pneumonic lesions were observed in all the experimentally infected kids. The pathogenicity of *M. ovipneumoniae* recorded in this study agrees with reports of <u>Goltz et al. (1986)</u>, <u>Azizi</u> <u>et al. (2011)</u> and <u>Black et al. (1988)</u>. The response of goats with mild fever, 4 days PI in group infected with *M. ovipneumoniae* trans-tracheally, agrees with the report of <u>Goltz et al. (1986)</u> who inoculated kids endo-bronchially with *M. ovipneumoniae*.

The mild conjunctivitis observed in some of the experimentally infected goats in this present study supports the reports of Nicholas (2002), McAuliffe et al. (2005), and Sharif and Muhammad (2009) that many *Mycoplasma* species are associated with respiratory diseases, arthritis, mastitis, and conjunctivitis.

Gross and histological lung lesions, viz, congestion, edema, bronchitis, bronchiolitis, emphysema and alveolitis, seen in our experimental goat kids were similar to the findings of <u>Goltz et al. (1986</u>); they reported development of clinical signs of disease with severe respiratory tract lesions in goats inoculated endobronchially with *M. ovipneumoniae*. Variation in susceptibility in the experimenttally infected goats observed in this study paralleled the report of <u>Goltz et al. (1986</u>). However, the mortality recorded in this present study was not recorded in the study of Goltz et al. (1986). This difference could be attributed to the degree of virulence of our M. ovipneumoniae strain. The results of Azizi et al. (2011) and Black et al. (1988) further suggested that M. ovipneumoniae is an important agent in respiratory diseases of SR. Azizi et al. (2011), in their study of the role of M. ovipneumoniae in pneumonic lungs of slaughtered sheep associated with M. ovipneumoniae reported the following pathological findings which agree with our findings: suppurative broncho-pneumonia, fibrinous bronchopneumonia and interstitial pneumonia. Meigs (2010) similarly reported that M. ovipneumoniae infection in lambs caused infiltration and expansion of bronchial/ bronchiolar submucosa by dense cuffs of moderate to large numbers of lymphocytes with macrophages, plasma cells, eosinophils and neutrophils. The presence of inflammatory cells within the respiratory epithelium, adjacent pulmonary interstitium, parenchyma and in the alveolar spaces were observed by Meigs (2010).

The findings in this study disagree with the reports of Martrenchar et al. (1995) and Thiaucourt et al. (1994) that M. ovipneumoniae was not pathogenic. In their work on the isolation and experimental study of M. mycoides subsp. mycoides LC and M. ovipneumoniae in goats in northern Cameroon, Martrenchar et al. (1995) reported that M. ovipneumoniae was not pathogenic despite its multiplication in the upper respiratory tract (nasal sinuses of goats) following experimental infection. However, they acknowledged that the type of strain, the inoculation route, previous exposure, the concentration and nature of the inoculum are factors that affect pathogenicity (Martrenchar et al., 1995).

The goats inoculated with M. arginini developed clinical signs similar to those of M. ovipneumoniae. Though fever was not observed in any of these groups, a goat in the group infected with M. arginini trans-tracheally developed hypothermia and died 6 days PI. This was in contrast to the report of Zamri-Saad et al. (1994) that the body temperature of all the goats inoculated with M. arginini remained normal throughout the study period. The gross and histologic lesions observed in goats inoculated with M. arginini in this study agree with the reports of Zamri-Saad et al. (1994) where slight conges-tion and moderate edema were recorded. They reported moderate bronchiolitis consisting of accumu-lation of a mixture of mononuclear cells and neutrophils in the subepithelial layer; the bronchiolar associated lymphoid tissue (BALT) was slightly hyperplastic and edema fluid was found in most alveoli. The interalveolar septa were thickened due to hyperaemia and the presence of neutrophils and mononuclear cells. Zamri-Saad et al. (1994) also

demonstrated that M. arginini can produce only mild lesions in the lung of goats and thus this may not lead to a serious disease. According to Zamri-Saad et al. (1994), the organism appeared to be eliminated early as a result of the inflammatory response following the infection. The findings in the group inoculated with M. arginini intravenously, in this study, agree with Zamri-Saad et al. (1994). In this group, mild lesions were observed in the lungs and only one goat died in this group 5 days PI. Goltz et al. (1986) also observed patho-logical lesions in the respiratory tract of goats inoculated with M. arginini in their study but did not attribute the lesions to M. arginini. They observed leukocytosis and increased fibrinogen level in the experimental goats and attributed these to pathophysiological response to the challenge. In this present study, the group inoculated trans-tracheally with M. arginini did not only show clinical signs of the respiratory tract, 2 out of the 4 goats in this group died within the experimental period suggesting that M. arginini is pathogenic. Of the many Mycoplasma species, M. arginini is regarded as non- pathogenic (Jones, 1985; Azizi et al., 2011) which prevails in goats and sheep and is isolated from various sites (Jones, 1985).

In this study, it was observed that mortality was high in the trans-tracheally infected goats than in the intravenously inoculated groups irrespective of the Mycoplasma species used. This finding suggests that the route of infection increases the virulence of Mycoplasma species. The deposition of Mycoplasma strains directly into the respiratory tract of the experimental goats might have enhanced the virulence of these strains in the respiratory system; while intravenous inoculation exposed these organisms to destruction by the body defence system before they could get to the respiratory system to initiate pneumonic lesions. However, this contradicts the report of Martrenchar et al. (1995) who recorded absence of pathogenicity for M. ovipneumoniae despite infecting the experimental goats intravenously and trans-tracheally.

In the present study, similar pathologic lesions were observed in the trachea irrespective of the route of experimental infection and the *Mycoplasma* species used as inocula. None of the earlier researchers documented any pathology in the trachea following experimental infection with *Mycoplasma* species.

CONCLUSION

In conclusion, this is the first report on the pathogenicity of mycoplasmas in small ruminants in Benue State, North-central Nigeria. The demonstration of the pathogenicity of local isolates of *M. ovipneumoniae* and *M. arginini* strains from small ruminants in the study area, contrary to the reports of many researchers in different parts of the world, should generate strong interest in research in the epidemiology, pathogenicity and pathogenesis of these species of *Mycoplasma* in Nigeria.

CONFLICT OF INTEREST

None of authors have any conflict of interest.

ACKNOWLEDGEMENT

We are grateful to Prof. PA Onyeyili, the Director of VTH, for approving a space where the experimental animals were housed and to Mr. JS Gberindyer for preparing the histopathology slides. The technical assistance of Dr. SS Adamu and Dr. E Ngbede is highly appreciated.

CONTRIBUTIONS OF AUTHORS

Akwuobu, Chinedu Adive: Carried out the field and laboratory works. Chah, Kennedy Foinkfu and Oboegbulem, Stephen Ike: were the supervisors. Rabo, Jude S.: was the pathologist that read the histopathology slides

REFERENCES

- Akwuobu CA, Ayling RD, Chah KF, Oboegbulem SI (2014). Studies into the prevalence of *Mycoplasma* species in small ruminants in Benue State, Northcentral Nigeria. Tropical Animal Health and Production, 46: 1087-1092.
- Awan MA, Abbas F, Yasinzai M, Nicholas RAJ, Babar S, Ayling RD, Attique MA, Ahmed Z (2009). Prevalence of *Mycoplasma capricolum* subspecies *capricolum* and *Mycoplasma putrefaciens* in goats in Pishin district of Balochistan. Paskistan Veterinary Journal, 29: 179-185.
- Ayling RD, Nicholas RAJ (2007). Mycoplasma respiratory infections. In: Aitken I.D. (Ed.), Diseases of sheep, 4ht ed. Blackwell Publishing, Moredun; pp 231-235.
- Azizi S, Tajbakhsh E, Rezaii A, Nekouei SH, Namjoo AR (2011). The role of *Mycoplasma ovipneumoniae* and *Mycoplasma arginini* in pneumonic lungs of slaughtered sheep. Revue de Médicine Vétérinaire, 162: 310-315.
- Black SR, Barker IK, Mehren KG, Crawshaw GJ, Rosendal S, Ruhnke L, Thorsen J, Carman PS (1988). An epizootic of *Mycoplasma ovipneumoniae* infection in captive Dall's sheep (*Ovis dalli*). Journal of Wildlife Diseases, 24: 627-635.
- Bölske G, Wilhemsson E, Twinamasiko E, Johansson K-E (1994). Detection of *Mycoplasma capricolum* subsp.

capripneumoniae in goats and sheep in Uganda. IOM Letters, 3: 19-20.

- DaMassa AJ, Wakenell PS, Brooks DL (1992). Mycoplasmas of goats and sheep. Journal of Veterinary Diagnostic Investigation, 4: 101-113.
- Drury RAB, Wallington EA (1980). Preparation and fixation of tissues. In: Drury RDB, Willington EA, editors. Carleton's Histological Technique. Oxford University Press; pp 41-54.
- Egwu GO, Adamu M, Mshelia GD, Bukar-Kolo YM (2012). Isolates of *Mycoplasma mycoides* subspecies *mycoides* (*SC*) in small ruminants in Sahel zone of Nigeria and its implications on disease control. African Journal of Biotechnology, 11: 6396-6401.
- Goltz JP, Rosendal S, McCraw BM, Ruhnke HL (1986). Experimental studies on the pathogenicity of *Mycoplasma ovipneumoniae* and *M. arginini* for the respiratory tract of goats. Canadian Journal of Veterinary Research, 50: 59-67.
- Jones GE (1985). The Pathogenicity of some ovine or caprine mycoplasmas in the lactating mammary gland of sheep and goats. Journal of Comparative Pathology, 95: 305-318.
- Kinde H, DaMassa AJ, Wakenell PS, Petty R (1994). Mycoplasma infection in a commercial goat diary caused by Mycoplasma agalactiae and Mycoplasma mycoides subsp. mycoides (caprine biotype). Journal of Diagnostic Investigation, 6: 423-427.
- Kusiluka L, Kambarage D (1996). Diseases caused by Mycoplasma. In: Diseases of small ruminants: a handbook – common diseases of sheep and goats in Sub-Sahara Africa. Edited and published by VETAID, Centre for Tropical Veterinary Medicine, Easter Bush, Roslin, Midlothian EH25 9RG Scotland; pp 63-65.
- Madanat A, Zendulková D, Pospíšil Z (2001). Contagious agalactia of sheep and goats. A Review. Acta Veterinaria Brno, 70: 403-412.
- March JB, Gammack C, Nicholas R (2000). Rapid detection of contagious caprine pleuropneumonia using a *Mycoplasma capricolum* subsp. *capripneumoniae* capsular polysaccharide-specific antigen detection latex agglutination test. Journal of Clinical Microbiology, 38: 4152-4159.
- Martrenchar A, Bouchel D, Zoyem N (1995). Isolation and experimental studies of *Mycoplasma mycoides* subsp. *mycoides* LC and *M. ovipneumoniae* in goats in Northern Cameroon. Small Ruminant Research, 16: 179-184.
- McAuliffe L, Ellis RJ, Lawes JR, Ayling RD, Nicholas RAJ (2005). 16S rDNA PCR and denaturing gradient gel electrophoresis; a single generic test for detecting and differentiating *Mycoplasma* species. Journal of Medical Microbiology, 54: 731-739.

- Meigs J (2010). The Armed Forces Institute of Pathology, Department of Veterinary Pathology, Conference 15 held on 21 April 2010.
- Muyzer G, de Waal EC, Uitterlinden AG (1993). Profiling of complex microbial populations by denaturing gradient gel electrophoresis analysis of polymerase chain reaction-amplified genes coding for 16S rRNA. Applied Environmental Microbiology, 59: 695-700.
- Nicholas RAJ (2002). Improvements in the diagnosis and control of diseases of small ruminants caused by mycoplasmas. Small Ruminant Research, 45: 145-149.
- Nicholas RAJ (2005). Contagious agalactia and other mycoplasmal mastitides of small ruminants. In: The Merck Veterinary Manual, 9th Edn., Merck and Co. Inc., Whitehouse Station, NJ, USA; pp 1114-1116.
- Nicholas RAJ, Lin Y, Sacse K, Hotzel KP, McAuliffe L, Miles RJ, Kelly DP (2008). Proposal that the strains of the *Mycoplasma* ovine/caprine serogroup 11 be reclassified as *Mycoplasma bovigenitalium*. International Journal of Systematic and Evolutionary Microbiology, 58: 308-312.
- OIE (2008). Contagious caprine pleuropneumonia. In: Terrestrial Manual, Chapter 2.7.6. Office International des Epizooties; pp 1000-1012.
- Peyraud A, Woubit S, Poveda JB, De la Fe C, Mercier P, Thiaucourt F (2003). A specific PCR for the detection of *Mycoplasma putrefaciens*, one of the agents of the contagious agalactia syndrome of goats. Molecular and Cellular Probes, 17: 289-294.
- Quinn PJ, Markey BK (2003). Mycoplasmas. In: Concise Review of Veterinary Microbiology. Blackwell Publishing Ltd, pp. 64-65.
- Sharif A, Muhammad G (2009). Mastitis control in dairy animals. Pakistan Veterinary Journal, 29: 145-148.
- Thiaucourt F, Bolske G (1996). Contagious caprine pleuropneumonia and other pulmonary mycoplasmoses of sheep and goats. Revue Scientifique et Technique, 15: 1397-414.
- Thiaucourt F, Bolske G, Libeau G, Le Goff C, Lefevre P-C (1994). The use of monoclonal antibodies in the diagnosis of contagious caprine pleuropneumonia (CCPP). Veterinary Microbiology, 41: 191-203.
- Thomas A, Dizier I, Trolin A, Mainil J, Linden A, Ball H, Bell C (2002). Isolation of *Mycoplasma* species from the lower respiratory tract of healthy cattle and cattle with respiratory disease in Belgium. The Veterinary Record, 151: 472-476.
- Verbisck-Bucker G, González-Candela M, Galián J, Cubero-Pablo MJ (2008). Epidemiology of *Mycoplasma agalactiae* infection in free-ranging Spanish Ibex (*Capra pyrenaica*) in Andalusia, Southern Spain. Journal of Wildlife Diseases, 44: 369-380.

- Wesonga HO, Bölske G, Thiaucourt F, Wanjohi C, Lindberg R (2004). Experimental contagious caprine pleuropneumonia: a long term study on the course of infection and pathology in a flock of goats infected with *Mycoplasma capricolum* subsp. *capripneumoniae*. Acta Veterinaria Scandinavica, 45: 167-179.
- Zamri-Saad M, Azri A, Nurida AB, Sheikh-Omar AR (1994). Experimental Respiratory Infection of Goats with *M. arginini* and *Pasteurella haemolytica* A2. Journal of Tropical Agricultural Sciences, 17: 239-242.
